NOMULA ANURADHA 07/12/2021 10:41:42

40 Years Female SRINIVASA HEART CENTRE,HNK,WGL.

Rate	99	. SINUS RHYTHM	normal P axis, V-rate 50- 99
RR	606	. MULTIFORM VENTRICULAR PREMATURE COMPLEXES	short R-R, variable morphology
PR	150	. ABERRANT CONDUCTION OF SV COMPLEX(ES)	aberrant shape, PR 80-220
QRSD	108	. LEFT AXIS DEVIATION	QRS axis (-30,-90)
QT	400	. BORDERLINE LOW VOLTAGE, EXTREMITY LEADS	all extremity leads <0.6mV
QTcB	514	. ABNORMAL R-WAVE PROGRESSION, LATE TRANSITION	QRS area<0 in V5/V6
QTcF	473	. BORDERLINE PROLONGED QT INTERVAL	QTc >485mS

--AXIS--

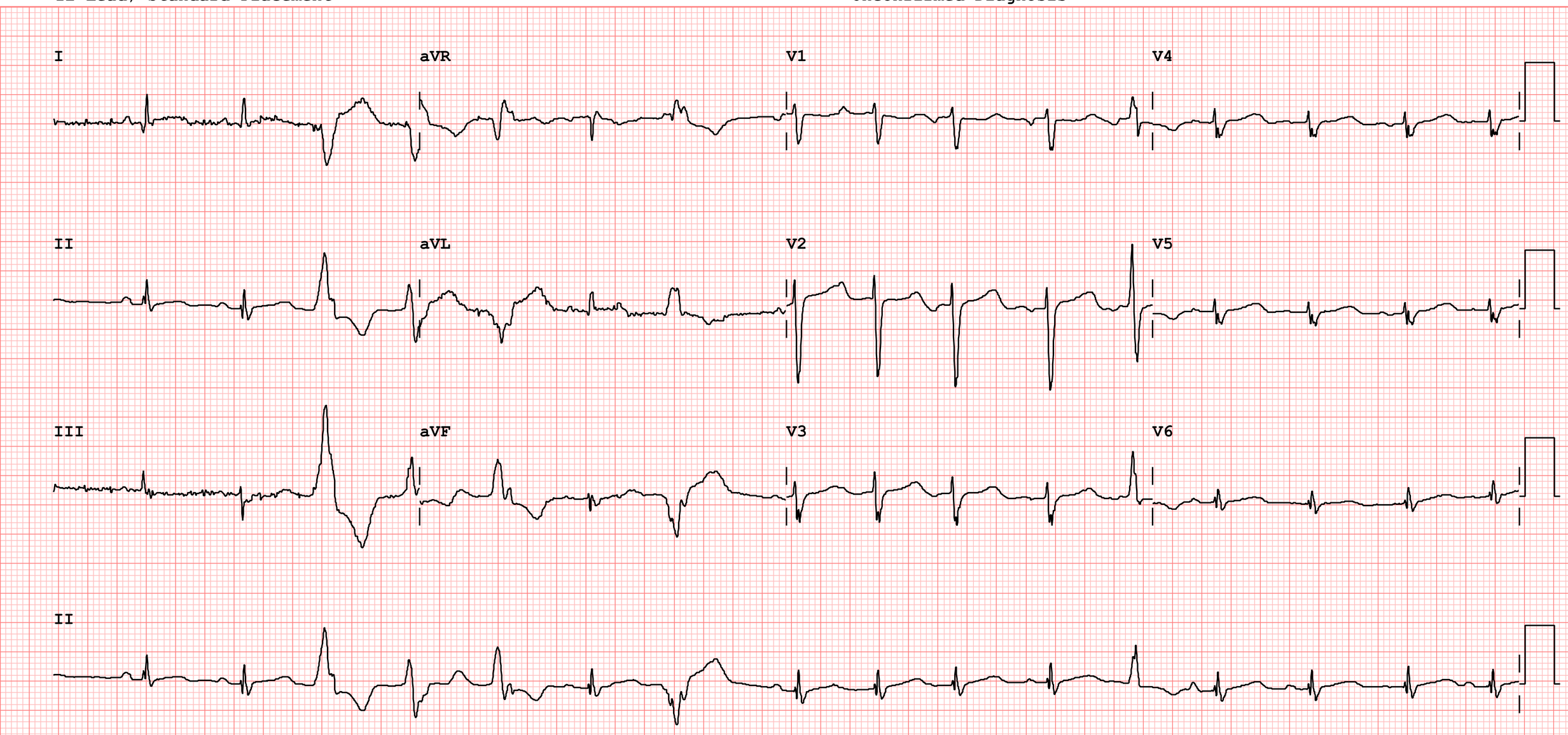
P -6

QRS -30

T 50

- ABNORMAL ECG -

12 Lead; Standard Placement Unconfirmed Diagnosis



Device: Speed: 25 mm/sec Limb: 10 mm/mV Chest: 10.0 mm/mV F 60~ 0.15-150 Hz 100B CL P?